

Critical limb ischemia left with complex BTK-CTO

Operators:

Andrej Schmidt and Axel Fischer

Clinic for Angiology

University Hospital Leipzig, Germany

Disclosure

Speaker name: Andrej Schmidt

.....

I have the following potential conflicts of interest to report:

- Consulting: Abbott, Cook, Relow Medical, Upstream Peripheral
- Speaker honorarium: Abbott, Bard/BD, Cordis ,Cook, Penumbra

Critical limb ischemia and BTK CTO left

- 58 years, male patient
- Forefoot gangrene left, Dig 1 and 3
- ABI left 0.40, Rutherford class 5
- Failed recanalisation attempt left elsewhere
- Diabetes mellitus type 2
- CAD, PTCA 2018
- Former smoker
- Adipositas permagna

Critical limb ischemia and BTK CTOs left



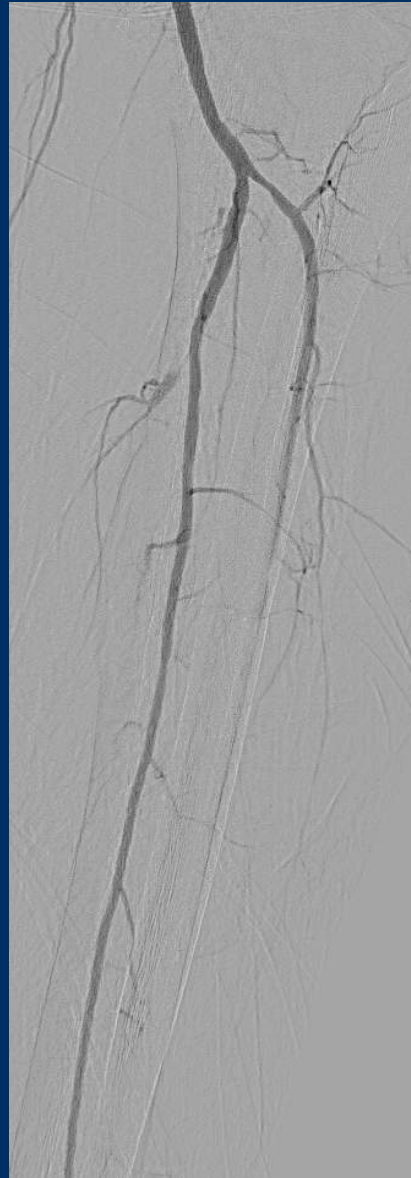

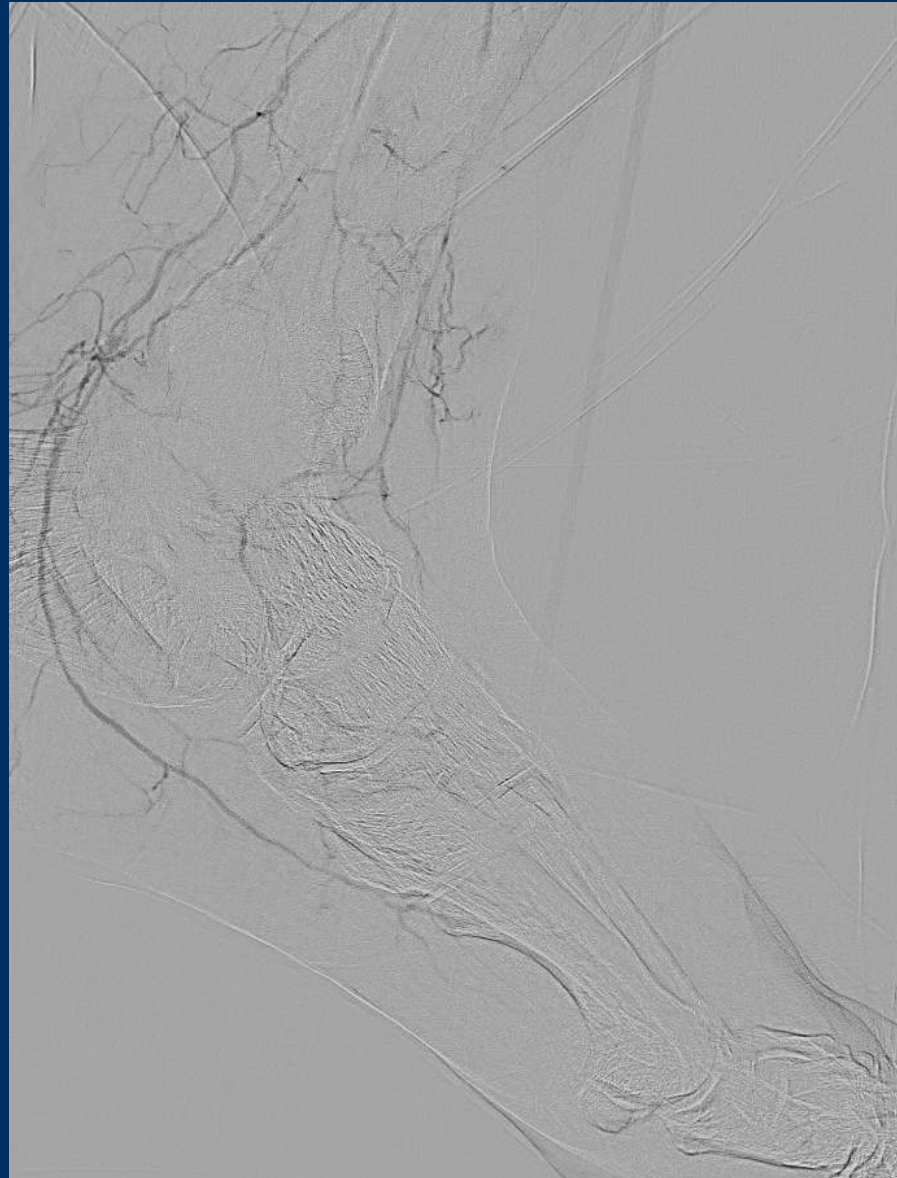

Procedural steps

- Antegrade access 6Fr
- Second attempt to pass the posterior tibial artery CTO
- 0.014" guidewire and low-profile balloons
- Potentially retrograde approach

Workhorse-Guidewire

- e.g. Command 14 (tip-load 2.5 g)
- or Command ES 14 (tip-load 3.5 g)



Specialty-Guidewire

- e.g. Hi-Torque Proceed 170T or 220T

