

Endovascular Treatment of a Common Femoral Artery Occlusion

Endovascular Treatment of a Common Femoral Artery CTO

68y old male patient

Clinical data:

- Restpain right leg during nighttime,
- Claudicatio intermittens right after 50 meters
- ABI right 0.56; left 0.81
- Minor stroke 2017
- CAD, PTCA 2018 and 2020
- Stenting of a symptomatic subclavian artery CTO 2021
- Former smoker

Endovascular Treatment of a Common Femoral Artery CTO



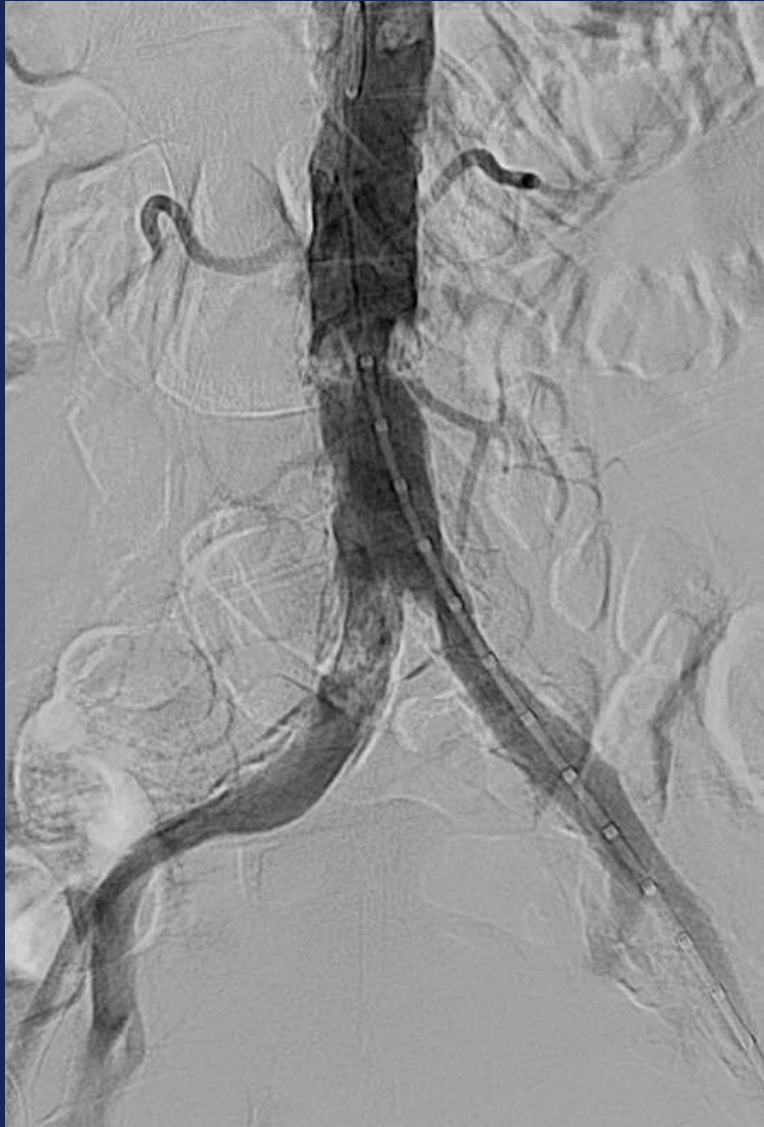

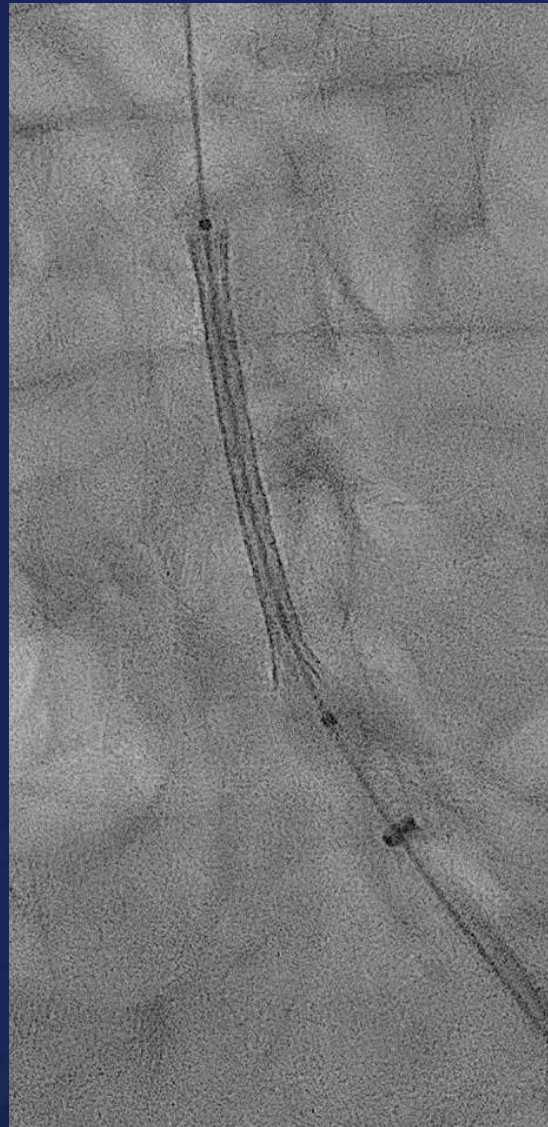

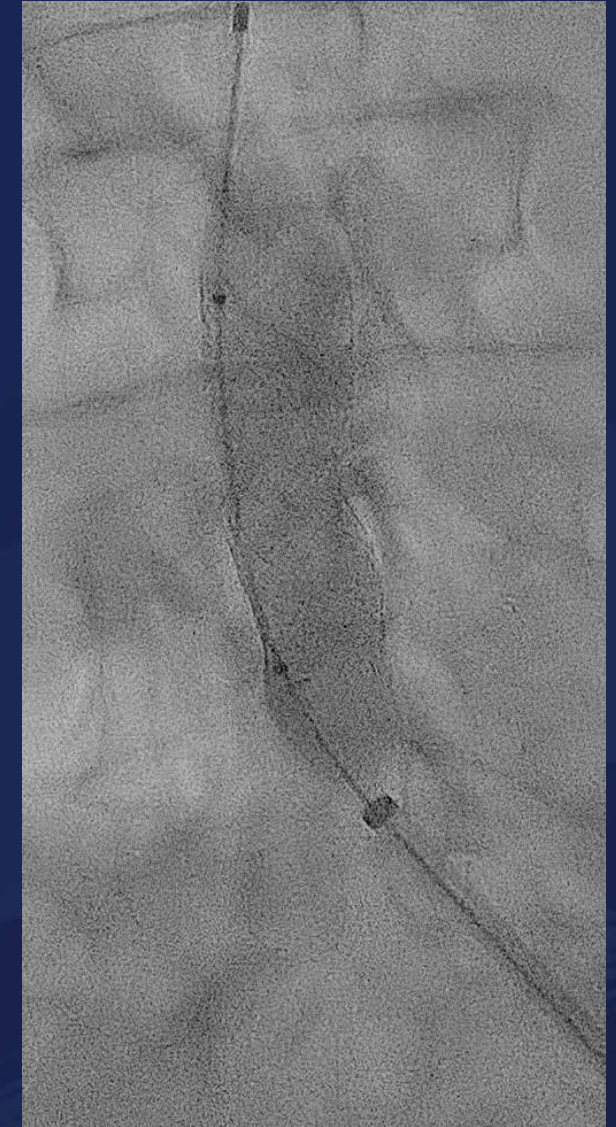

12/49mm covered aortic stent

18mm Ø postdilatation

Endovascular Treatment of a Common Femoral Artery CTO



